

OLGU SUNUMU CASE REPORT

DOI: 10.24179/kbbbbc.2021-83948

Frontocutaneous Fistula Secondary to Pott's Puffy Tumor: A Rare Complication of Acute Sinusitis

Pott's Puffy Tümörüne Sekonder Gelişen Frontokutanöz Fistül: Akut Sinüzitin Nadir Bir Komplikasyonu

^{1b} Tijen CEYLAN^a, ^{1b} Burak HAZIR^b, ^{1b} Muammer Melih ŞAHİN^b, ^{1b} Alper CEYLAN^b

^aGazi University, Mediko, Ankara, TURKEY

^bDepartment of Otorhinolaryngology, Gazi University Faculty of Medicine, Ankara, TURKEY

ABSTRACT Pott's puffy tumor (PPT) is frontal bone osteomyelitis and subperiosteal abscess caused by frontal sinusitis or rarely trauma. Headache, frontal swelling, nasal congestion, nasal discharge are the main symptoms, but in some patients, it does not cause symptoms other than swelling and can cause intracranial complications and lead to fatal problems. Magnetic resonance imaging or computed tomography helps the diagnosis of PPT and its complications. Successful results are taken with timely diagnosis, appropriate antibiotherapy and surgical treatment. By presenting our PPT case involving a fistula formed between the frontal sinus and forehead which can be forgotten because it is rarely seen, we aimed to emphasize that life-threatening problems can be prevented with appropriate treatment.

Keywords: Pott puffy tumor; sinusitis; complications; endoscopy; cutaneous fistula

ÖZET Pott'un şişkin tümörü, frontal sinüzitin ya da nadir olarak travmanın neden olduğu, frontal kemik osteomyeliti ve subperiosteal apse ile karakterize bir tablodur. Baş ağrısı, frontal şişlik, burun tıkanıklığı, burun akıntısı başlıca semptomları olup, bazı hastalarda şişlik dışında semptom vermeyip sinsi bir şekilde intrakraniyal komplikasyonlara neden olarak ölümcül problemlere yol açabilmektedir. Manyetik rezonans görüntüleme ya da bilgisayarlı tomografi, Pott'un şişkin tümörü ve komplikasyonlarının teşhisine yardımcı olur. Erken teşhis, uygun antibiyoterapi ve cerrahi tedavi ile başarılı sonuçlar alınmaktadır. Biz, ciltte fistülize hâle gelmiş Pott'un şişkin tümörü olgumuz üzerinden nadir görülen ve bu yüzden tanıda unutulabilen bu hastalığı konuşarak, uygun tedavi ile hayatı tehdit edici problemlerin engellenebileceğini vurgulamayı amaçladık.

Anahtar Kelimeler: Pott puffy tümörü; sinüzit; komplikasyonlar; endoskopi; kutanöz fistül

Pott's puffy tumor (PPT) was firstly described by Percival Pott in 1760.¹ With the increasing use of antibiotics, the frequency of this rare disease, which is mostly a complication of sinusitis, has decreased even more. The disease may rarely progress and a cutaneous fistula can be formed.² Although it is most common after acute sinusitis, it can also be seen after trauma, surgery, cocaine use, insect bite, mastoiditis or dental infections.³ It can occur due to hematogenous spread of the infection or to direct extension of infection. It is more common in adolescence due to in-

creased diploic vein flow rate.⁴ It can lead to intracranial complications by direct spread with bone erosion or through diploic veins.⁴ The patient may present with cranial complications, especially in patients who are treated inappropriately and the symptoms are not severe and ignored because of this.⁵

CASE REPORT

A 47-year-old male patient presented to our clinic with swelling of the forehead which had first appeared one week earlier, headache and erythematous

Correspondence: Burak HAZIR

Department of Otorhinolaryngology, Gazi University Faculty of Medicine, Ankara, TURKEY/TÜRKİYE

E-mail: b_hazir@hotmail.com



Peer review under responsibility of Journal of Ear Nose Throat and Head Neck Surgery.

Received: 20 Apr 2021

Received in revised form: 08 Jun 2021

Accepted: 24 Jun 2021

Available online: 08 Jul 2021

1307-7384 / Copyright © 2020 Turkey Association of Society of Ear Nose Throat and Head Neck Surgery. Production and hosting by Türkiye Klinikleri.

This is an open access article under the CC BY-NC-ND license (<https://creativecommons.org/licenses/by-nc-nd/4.0/>).

ulcerated lesion on forehead skin. Diagnostic nasal endoscopy shows thick purulent discharge in the left middle meatus.

In the laboratory examination, the leukocyte count was found to be 10,500 cells/uL. Paranasal computed tomography (CT) scan showed soft tissues masses at left maxillary, ethmoid and frontal sinus (Figure 1). There was a bony erosion at the anterior wall of frontal sinus (Figure 2). In the cranial magnetic resonance imaging (MRI) performed to evaluate the complications, there was dural thickening and pathological contrast enhancement in the frontal lobe (Figure 3). Intravenous (IV) antibiotics (ceftriaxone and metronidazole) were initiated in the patient who was hospitalized with the diagnosis of frontocutaneous fistula secondary to PPT. On the second day of the treatment, endoscopic sinus surgery was performed, the frontal sinus ostium was enlarged, the fistulized area was enlarged to the skin externally, the purulent material in the frontal sinus was completely removed, and a drain was placed to the skin (Figure 4, Figure 5, Figure 6, Figure 7). Culture was taken from that purulent material. The culture was negative. The patient whose symptoms regressed on the 14th day of IV antibiotherapy was discharged. Antibiotherapy (cefixime) was completed to 4 weeks. No recurrence occurred in the five-year follow-up. Patient was followed up with endoscopic examination. There was no need for imaging methods.

Informed consent for this case report was taken from the patient.

DISCUSSION

Although rare, PPT still appears as a complication of sinusitis. Its rare occurrence prevents coming to mind, especially in people with suppressed symptoms. The sinocutaneous fistula is particularly located in the frontal or orbital regions because they are less resistant to infection.⁶ Intracranial complications seen in PPT are meningitis, subdural, epidural or intracerebral abscesses and sagittal sinus thrombosis.⁵ MRI or CT helps the diagnosis of PPT especially in the patient with suppressed symptoms.² Soft tissue and skin

infections, skin tumors and hematoma should be considered in the differential diagnosis of PPT. PPT treatment consists of surgical and medical treatment. Surgery can be performed with endoscopic or external approach. In the past years external approach was usually performed to drain the abscess and clean the necrotic bones.⁷

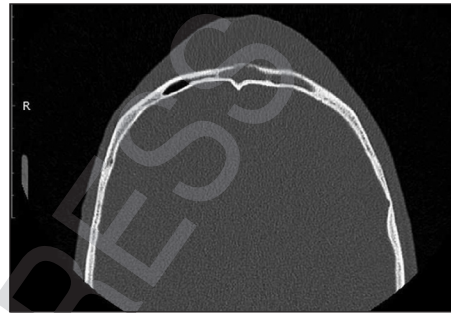

FIGURE 1: Computed tomography shows frontal sinus anterior bone erosion.

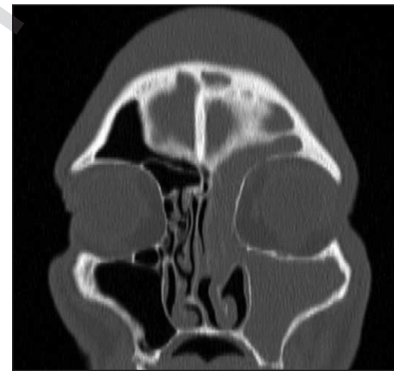

FIGURE 2: Computed tomography shows left maxillary, ethmoidal and frontal sinus inflammation.

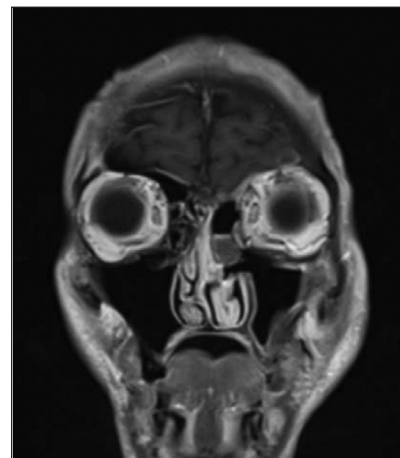

FIGURE 3: Magnetic resonance shows left dural thickening.



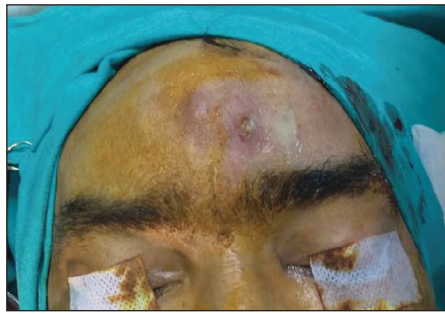

FIGURE 4: Frontocutaneous fistula.

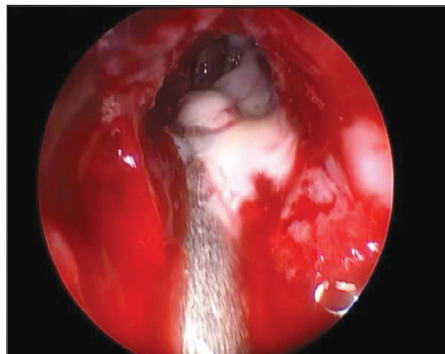

FIGURE 5: Purulent secretions in frontal sinus.

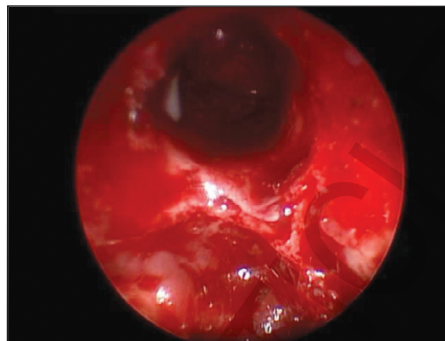

FIGURE 6: Purulent secretions removed.



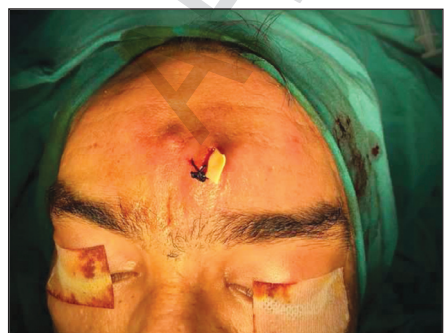

FIGURE 7: Draining the abscess and insertion a penrose drain.

This is a fast and effective method, but beside scar its disadvantages are that it cannot reach frontal recess completely and cannot clean the other sinuses. Now, functional endoscopic sinus surgery is usually performed alone or with external techniques successfully in PPT treatment.⁸ Its use alone is less invasive and causes less morbidity. Recovery is shorter than external technique. Antibiotics are used in medical treatment. With the antibiotics given in sufficient doses and time, the infection is eradicated and its spread and recurrence is prevented. Empiric antibiotic therapy must begin at the time of diagnosis. After culture results the antibiotherapy can be narrowed. Since our culture results were negative, the patient's empiric antibiotic therapy continued throughout the hospitalization. Although there is no consensus in the literature, antibiotic treatment is generally expected to continue for 6-8 weeks. Commonly used antibiotics are clindamycin, ceftriaxone, metronidazole, and vancomycin.⁷

As in our patient, even in complicated PPT fistulized to the skin, with appropriate antibiotherapy and adequate surgical treatment, satisfactory results can be taken without the emergence of life-threatening complications of the disease. Especially in skin lesions and swelling in the frontal region, even if PPT symptoms are not present completely, we should evaluate this area with imaging methods. PPT is a serious condition that can lead to life-threatening complications if left untreated.

Source of Finance

During this study, no financial or spiritual support was received neither from any pharmaceutical company that has a direct connection with the research subject, nor from a company that provides or produces medical instruments and materials which may negatively affect the evaluation process of this study.

Conflict of Interest

No conflicts of interest between the authors and / or family members of the scientific and medical committee members or members of the potential conflicts of interest, counseling, expertise, working conditions, share holding and similar situations in any firm.

Authorship Contributions

Idea/Concept: Tijen Ceylan, Burak Hazır, Muammer Melih Şahin, Alper Ceylan; **Design:** Tijen Ceylan, Burak Hazır,

Muammer Melih Şahin; **Control/Supervision:** Tijen Ceylan, Alper Ceylan; **Data Collection and/or Processing:** Tijen Ceylan, Burak Hazır; **Analysis and/or Interpretation:** Tijen Ceylan, Muammer Melih Şahin, Alper Ceylan; **Literature Review:** Tijen Ceylan, Burak Hazır; **Writing the Article:**

Tijen Ceylan, Burak Hazır; Muammer Melih Şahin, Alper Ceylan; **Critical Review:** Tijen Ceylan, Burak Hazır, Muammer Melih Şahin, Alper Ceylan; **References and Findings:** Tijen Ceylan, Burak Hazır, Muammer Melih Şahin, Alper Ceylan; **Materials:** Tijen Ceylan, Burak Hazır, Muammer Melih Şahin, Alper Ceylan.

REFERENCES

1. Forgie SE, Marrie TJ. Pott's puffy tumor. Am J Med. 2008;121(12):1041-2. PMID: 19028195
2. Min HJ, Kim KS. Frontocutaneous fistula secondary to Pott's puffy tumor. Ear Nose Throat J. 2020;99(9):NP101-2. PMID: 31189353
3. Heale L, Zahanova S, Bismilla Z. Pott puffy tumour in a five-year-old girl. CMAJ. 2015; 187(6):433-5. PMID: 25421987; PMCID: PMC 4387036
4. Salomão JF, Cervante TP, Bellas AR, Boechat MC, Pone SM, Pone MV, et al. Neurosurgical implications of Pott's puffy tumor in children and adolescents. Childs Nerv Syst. 2014; 30(9):1527-34. PMID: 24996535
5. Ketenci I, Unlü Y, Tucer B, Vural A. The Pott's puffy tumor: a dangerous sign for intracranial complications. Eur Arch Otorhinolaryngol. 2011;268(12):1755-63. PMID: 21660452
6. McDermott C, O'Sullivan R, McMahon G. An unusual cause of headache: Pott's puffy tumour. Eur J Emerg Med. 2007;14(3):170-3. PMID: 17473615
7. Koltsidopoulos P, Papageorgiou E, Skoulakis C. Pott's puffy tumor in children: A review of the literature. Laryngoscope. 2020;130(1): 225-31. PMID: 30570150
8. Deutsch E, Hevron I, Eilon A. Pott's puffy tumor treated by endoscopic frontal sinusotomy. Rhinology. 2000;38(4):177-80. PMID: 11190752